

Photography Guidelines for Imaging



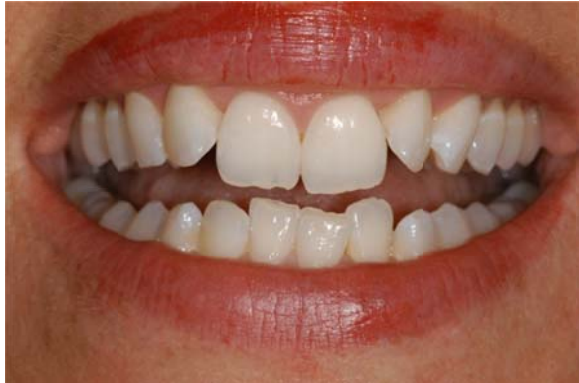

- Smile fills the frame
- Occlusal plane is level
- Teeth slightly separated
- Gingival margins are exposed
- Lighting and focus is good in the buccal corridors
- Straight shot: Not angled up or down



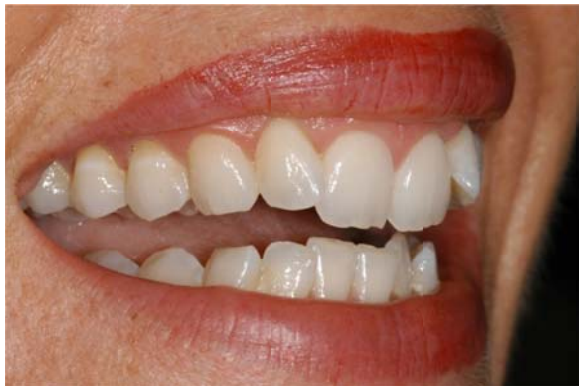

- Smile fills the frame
- Occlusal plane is level
- Teeth slightly separated
- Gingival margins are exposed
- Lateral is centered in photo
- Focus and lighting is good
- Straight shot: not angled up or down



- Face fills the frame
- Occlusal plane is level
- Teeth slightly separated
- Gingival margins are exposed
- Focus and lighting is good
- Straight shot: not angled up or down